



Dr. Sujata Bhatia
 Kihei Orthodontics
 Kihei, HI

www.kiheiorthodonticsmaui.com

TREATMENT SUMMARY

PATIENT 27-year-old female

CHIEF CONCERN "I am unable to chew my food properly because my teeth don't mesh well."

DIAGNOSIS Right: Class III
 Left: Class II

Bilateral posterior crossbite, with anterior open bite. Moderate to severe crowding in the upper and lower arches.

LENGTH OF TREATMENT 19 months

OF ALIGNERS USED Upper: 39
 Lower: 39

ADDITIONAL TREATMENT None

RETENTION Upper: Vivera®
 Lower: Vivera® over bonded lingual



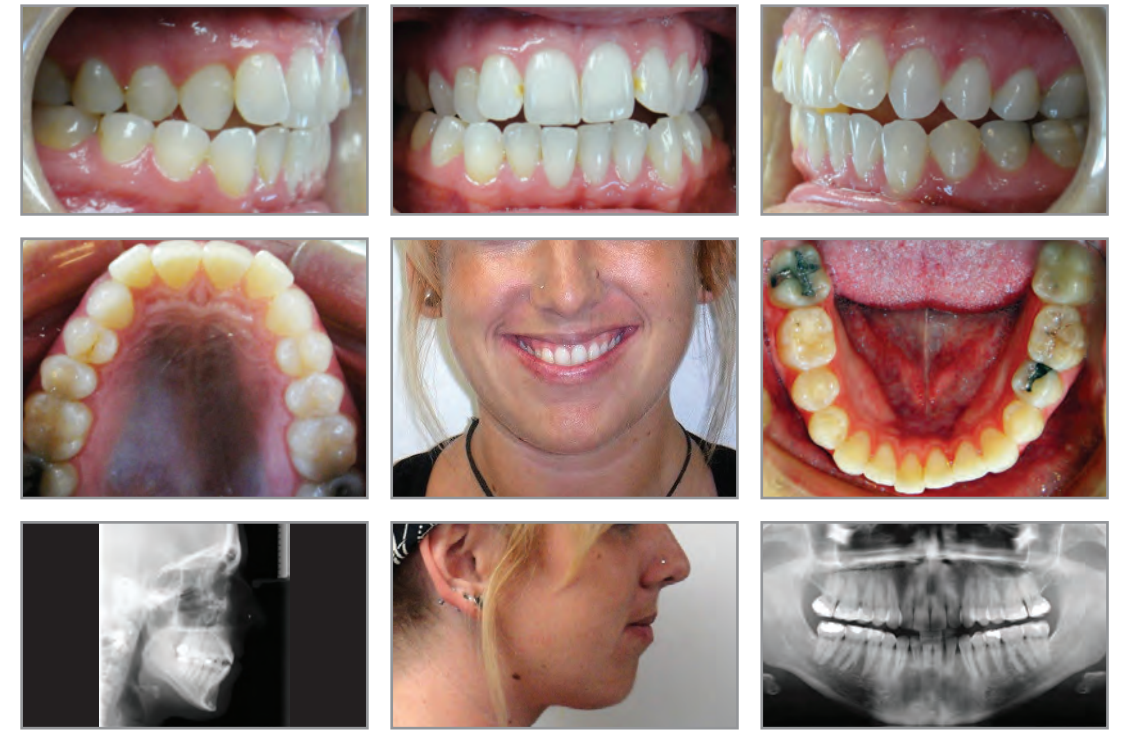

BEFORE



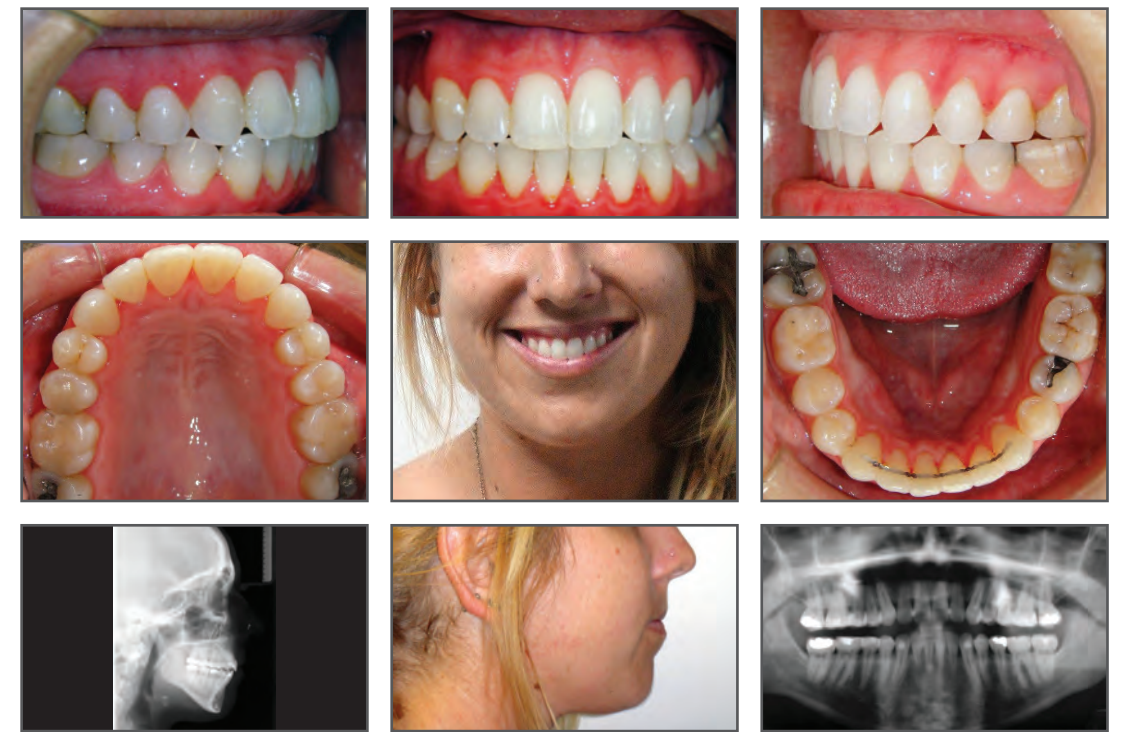

AFTER

