



Dr. Sujata Bhatia  
Kihei \* Lahaina Orthodontics  
Maui, HI  
[www.KiheiOrthodonticsMaui.com](http://www.KiheiOrthodonticsMaui.com)



## Treatment Summary

**Patient:** 15 year-old male

**Chief Concern:** Crossbite

**Diagnosis:** Right: Class I  
Left: Class II

Anterior and posterior crossbite on the left side, retrognathic mandible, upper midline shifted to the right and lower midline shifted to the left.

**Length of Treatment:** 26 months

**Number of Aligners Used:** Upper: 12  
Lower: 13

**Auxiliaries Used:** Rapid palatal expander prior to starting Invisalign treatment. Asymmetrical elastics (right side Class III, left side Class II) throughout the entire treatment.

**Retention:** Upper: Viverra® retainers  
Lower: Viverra® retainers

BEFORE



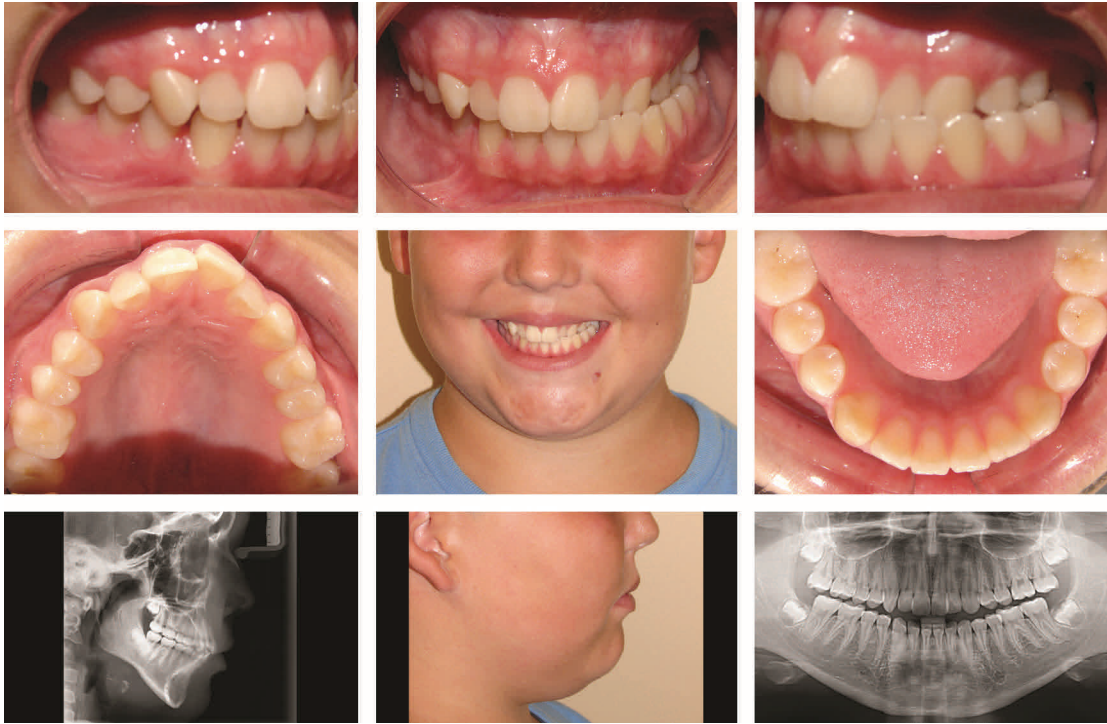

AFTER

