



Dr. Sujata Bhatia  
Kihei \* Lahaina Orthodontics  
Maui, HI  
[www.KiheiOrthodonticsMaui.com](http://www.KiheiOrthodonticsMaui.com)



## Treatment Summary

<b>Patient:</b>	13 year-old female
<b>Chief Concern:</b>	"Overlapping front top."
<b>Diagnosis:</b>	Right: Class I Left: Class I
	Mild upper and moderate lower crowding, severely closed overbite, moderate overjet from flared upper incisors, and upper midline shifted to the left.
<b>Length of Treatment:</b>	16 months
<b>Number of Aligners Used:</b>	Upper: 30 Lower: 30
<b>Auxiliaries Used:</b>	None
<b>Retention:</b>	Upper: Essix® retainer Lower: Bonded lingual retainer

BEFORE



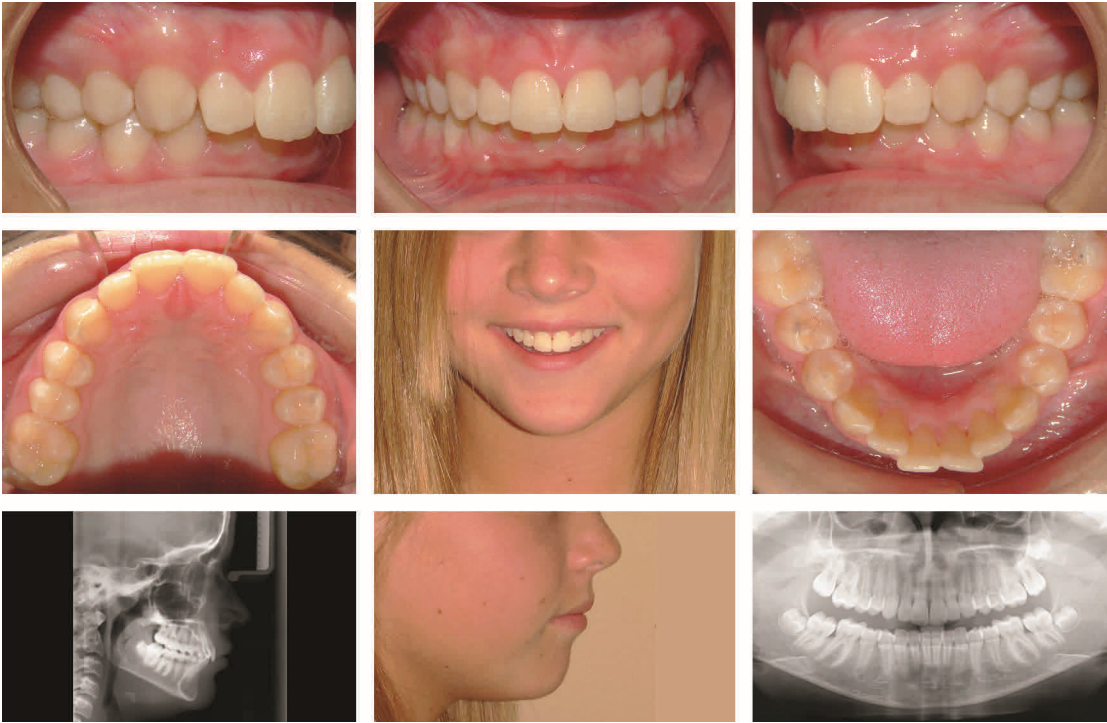

AFTER

